

Dysphagia: A Comprehensive Review of Causes, Diagnosis, and Management

Revendra Parganiha^{1*}

¹KIPS, Shri Shankaracharya Professional University, Bhilai, Chhattisgarh, India

*Corresponding Author E-mail: parganiharevendra@gmail.com

Abstract:

Dysphagia, defined as difficulty in swallowing, is a clinically significant condition with diverse etiologies ranging from neurological and muscular disorders to structural and obstructive lesions. It affects individuals across all age groups but is particularly prevalent among elderly patients and those with neurological diseases such as stroke, Parkinson's disease, and Alzheimer's disease. Dysphagia may be classified into oropharyngeal and esophageal types depending on the anatomical location of impairment. Accurate diagnosis requires a systematic approach involving clinical evaluation, imaging, and instrumental assessments such as videofluoroscopic swallow study (VFSS) and fiberoptic endoscopic evaluation of swallowing (FEES). Management strategies are individualized and may include dietary modification, rehabilitative therapy, pharmacological treatment, surgical interventions, and nutritional support. Early recognition and multidisciplinary care are essential to prevent serious complications such as aspiration pneumonia, malnutrition, dehydration, and reduced quality of life. This review provides a comprehensive overview of dysphagia, including its pathophysiology, classification, causes, diagnostic approaches, and current management strategies.

Keywords: Dysphagia, Swallowing disorder, Oropharyngeal dysphagia, Esophageal dysphagia, Aspiration, Management strategies, Diagnostic evaluation

Received: Jan. 21, 2026

Revised: Feb. 18, 2026

Accepted: March. 22, 2026

Published: June 10, 2026

DOI:

<https://jppp.nknpub.com/1/issue/archive>

This is an Open Access article distributed under the terms of the Creative Commons Attribution (CC BY NC), which permits unrestricted use, distribution, and reproduction in any medium, as long as the original authors and source are cited. No permission is required from the authors or the publishers. (<https://creativecommons.org/licenses/by-nc/4.0/>)

1. Introduction

Swallowing is a highly coordinated and semi-automatic neuromuscular process that ensures the safe and efficient transport of food and liquids from the oral cavity to the stomach while simultaneously protecting the airway from aspiration. Although it appears simple and effortless in healthy individuals, swallowing involves a precisely timed sequence of voluntary and involuntary events that depend on the integrated function of the central nervous system, peripheral nerves, and multiple muscle groups¹⁻². The process requires structural integrity of the oral cavity, pharynx, larynx, and esophagus, along with intact sensory feedback and motor

coordination. Approximately 50 pairs of striated muscles participate in swallowing, activated and inhibited in a synchronized pattern under cortical and brainstem regulation, particularly through the swallowing center located in the medulla oblongata. Even minor disruption in this finely tuned system can impair swallowing safety and efficiency, resulting in dysphagia.

Physiologically, swallowing is divided into four distinct but overlapping phases: oral preparatory, oral propulsive, pharyngeal, and esophageal phases. The oral preparatory phase is voluntary and involves mastication and bolus formation. The tongue, cheeks, and jaw work together to manipulate food into a cohesive bolus. Saliva plays a crucial role in lubrication and enzymatic digestion, facilitating bolus formation and transit. The oral propulsive phase begins when the tongue elevates against the hard palate, pushing the bolus posteriorly toward the oropharynx. Once the bolus reaches the posterior oral cavity, the swallowing reflex is triggered³⁻⁴.

The pharyngeal phase is largely involuntary and represents a critical stage for airway protection. The soft palate elevates to prevent nasopharyngeal regurgitation, while the larynx elevates and moves anteriorly. The epiglottis tilts downward, and the vocal folds adduct to seal the airway. Simultaneously, the upper esophageal sphincter (UES) relaxes to allow bolus entry into the esophagus. This phase is rapid, typically lasting less than one second, yet requires precise neuromuscular coordination. Any delay or dysfunction during this stage significantly increases the risk of aspiration⁵.

The esophageal phase involves peristaltic contractions that propel the bolus toward the stomach. These coordinated waves of smooth muscle contraction are regulated by the enteric nervous system and vagal input. The lower esophageal sphincter (LES) relaxes to permit entry of the bolus into the stomach. Disorders affecting esophageal motility, structural integrity, or sphincter relaxation may impair bolus transit and contribute to dysphagia⁶.

Dysphagia, defined as difficulty or discomfort in swallowing, occurs when any component of this complex mechanism is disrupted. It is not a disease itself but rather a symptom of underlying pathology. Dysphagia can arise from neurological impairment, muscular weakness, structural obstruction, inflammatory conditions, or iatrogenic causes such as surgery or radiation therapy. The condition may affect individuals of any age, but its prevalence increases significantly with aging and chronic illness⁷.

Epidemiological data indicate that dysphagia is highly prevalent among older adults. Community-based studies estimate prevalence rates between 10% and 33%, although these figures may underestimate the true burden due to underreporting and silent cases. In hospitalized or long-term care populations, prevalence may reach 50% or higher. Age-related physiological changes, including sarcopenia, reduced sensory perception, delayed reflexes, and

decreased salivary production, contribute to increased vulnerability in elderly individuals. This age-associated decline in swallowing function is sometimes referred to as presbyphagia. While presbyphagia may not always result in clinical dysphagia, it lowers physiological reserve and increases susceptibility to complications during acute illness ⁸⁻⁹.

Post-stroke dysphagia is particularly common and clinically significant. Approximately 30% to 60% of patients experience swallowing impairment in the acute phase following a stroke. Lesions affecting cortical, subcortical, or brainstem regions can disrupt the neural pathways responsible for swallowing coordination. Brainstem strokes, especially those involving the medulla, are strongly associated with severe dysphagia because of direct involvement of the central pattern generator. Although some patients recover swallowing function over time, others develop persistent impairment that requires long-term management ¹⁰.

Neurodegenerative disorders also demonstrate a strong association with dysphagia. In Parkinson's disease, bradykinesia and rigidity affect oropharyngeal muscles, leading to delayed swallow initiation, reduced laryngeal elevation, and impaired airway protection. Dysphagia in Parkinson's disease often progresses insidiously and may be underrecognized until complications arise. Multiple sclerosis can disrupt neural conduction pathways through demyelination, resulting in disorganized swallowing. Amyotrophic lateral sclerosis affects both upper and lower motor neurons, leading to progressive weakness of bulbar muscles and severe dysphagia. Dementia further complicates swallowing due to impaired cognition, reduced awareness, and decreased ability to follow safe feeding strategies ¹¹.

Dysphagia is also highly prevalent among patients with head and neck cancer. Tumor growth may directly obstruct the oropharyngeal or esophageal lumen, infiltrate muscles involved in swallowing, or compromise neural pathways. In addition, treatments such as surgery, radiotherapy, and chemotherapy frequently contribute to swallowing dysfunction. Surgical resection can alter anatomical structures, while radiation therapy may induce fibrosis, xerostomia, reduced tissue elasticity, and long-term neuromuscular impairment. Prevalence rates among head and neck cancer patients range from 20% to 70%, depending on tumor location, stage, and treatment modality. Importantly, dysphagia may persist long after cancer treatment has concluded, significantly affecting survivorship and quality of life ¹².

The clinical significance of dysphagia extends far beyond difficulty eating. One of the most serious complications is aspiration, defined as the entry of food, liquid, or saliva into the airway below the level of the vocal cords. Aspiration may trigger coughing and choking; however, in many neurological conditions, it occurs silently without a protective cough reflex. Silent aspiration is particularly dangerous because it may remain undetected until respiratory complications develop. Recurrent aspiration can lead to aspiration pneumonia, a potentially life-threatening condition associated with prolonged hospitalization, increased healthcare

costs, and elevated mortality rates. Aspiration pneumonia is a leading cause of morbidity in elderly and neurologically impaired populations ¹³.

Malnutrition and dehydration represent additional critical consequences of dysphagia. Difficulty swallowing may reduce oral intake due to fear of choking, fatigue during meals, or prolonged mealtime duration. Inadequate intake leads to weight loss, muscle wasting, frailty, and compromised immune function. Micronutrient deficiencies, including deficiencies of iron, vitamin B12, folate, and zinc, may develop and further impair healing and immune defense. Dehydration may result in electrolyte imbalances, confusion, urinary tract infections, and renal complications. In cancer patients, malnutrition may negatively affect tolerance to therapy, wound healing, and overall prognosis ¹⁴.

Beyond physical health, dysphagia profoundly affects psychological and social well-being. Eating is a central component of social interaction, cultural practices, and daily routine. Individuals with dysphagia may avoid social gatherings or public dining due to embarrassment or fear of choking. Anxiety surrounding meals can lead to reduced appetite and further nutritional decline. Depression and reduced self-esteem are common, particularly when feeding tubes become necessary. Loss of independence in eating may contribute to feelings of dependency and diminished dignity, especially in elderly individuals or those with progressive neurological disease ¹⁵.

From a healthcare systems perspective, dysphagia imposes substantial economic and resource burdens. Patients with untreated swallowing disorders often experience longer hospital stays, higher readmission rates, and increased need for institutional care. Early identification and management are therefore essential not only for improving patient outcomes but also for reducing healthcare costs. Screening programs in high-risk populations, such as post-stroke units and long-term care facilities, have demonstrated benefits in reducing aspiration-related complications.

Understanding the pathophysiology and epidemiology of dysphagia is essential for developing effective diagnostic and therapeutic strategies. The condition encompasses a broad spectrum of etiologies, clinical presentations, and severity levels. Some patients experience mild discomfort with solid foods, while others are unable to swallow even saliva safely. Because dysphagia may signal serious underlying disease, including malignancy or progressive neurological disorder, thorough evaluation is crucial. In summary, swallowing is a sophisticated neuromuscular function requiring coordinated activity of numerous anatomical and neural components. Dysphagia arises when this coordination is disrupted by neurological, structural, muscular, or systemic pathology. The condition is highly prevalent among older adults, stroke survivors, individuals with neurodegenerative disorders, and patients with head and neck cancer. Its consequences include aspiration pneumonia, malnutrition, dehydration, and

significant psychosocial distress. Given its widespread impact and potential severity, dysphagia represents an important clinical condition that warrants early recognition, comprehensive assessment, and multidisciplinary management.

2. Overview and Classification of Dysphagia

Dysphagia is a heterogeneous clinical condition that reflects impairment in any phase of the swallowing process. Because swallowing involves coordinated activity of oral, pharyngeal, laryngeal, and esophageal structures under neural control, dysfunction may occur at different anatomical levels. For clinical and diagnostic purposes, dysphagia is broadly classified into two major categories: oropharyngeal dysphagia and esophageal dysphagia. This classification is based on the anatomical site at which the swallowing process becomes impaired and is essential for guiding further evaluation and management.

A careful and structured patient history plays a central role in differentiating these two forms. Patients with oropharyngeal dysphagia often report difficulty initiating a swallow, coughing or choking immediately after attempting to swallow, nasal regurgitation, drooling, or a sensation of food remaining in the throat. Voice changes after swallowing, such as a “wet” or gurgly voice, may indicate laryngeal penetration or aspiration. In contrast, individuals with esophageal dysphagia typically describe the sensation of food sticking in the chest or retrosternal region several seconds after swallowing. They may experience regurgitation of undigested food, chest discomfort, or progressive difficulty with solid foods. The timing of symptoms in relation to swallowing is therefore a key clinical clue ¹⁶⁻¹⁷.

Beyond anatomical classification, dysphagia may also be characterized according to underlying pathophysiology. Causes may be broadly divided into mechanical obstruction, motility disorders, neuromuscular dysfunction, inflammatory processes, or systemic disease. The distinction between difficulty with solids alone versus both solids and liquids further aids diagnostic reasoning. Mechanical obstruction generally presents with progressive difficulty swallowing solid foods first, while motility disorders often cause simultaneous impairment with both solids and liquids.

In clinical practice, dysphagia is rarely an isolated disorder. It frequently reflects underlying neurological, structural, or systemic disease. Therefore, classification serves not only as a descriptive framework but also as a roadmap for targeted investigation and therapy. Understanding the functional anatomy and neural control of swallowing is fundamental to appreciating the mechanisms underlying each type ¹⁸.

2.1 Oropharyngeal Dysphagia

Oropharyngeal dysphagia refers to impairment in the oral preparatory, oral propulsive, or pharyngeal phases of swallowing. In this form, the primary difficulty lies in transferring the food bolus from the mouth through the pharynx and into the esophagus. Because this stage of swallowing is closely linked to airway protection, oropharyngeal dysphagia carries a particularly high risk of aspiration.

The pathophysiology of oropharyngeal dysphagia often involves impaired coordination between swallowing and respiration. Normally, swallowing briefly interrupts respiration in a protective pause known as swallowing apnea. During this time, the larynx elevates and moves anteriorly, the epiglottis folds over the glottis, and the vocal cords adduct to prevent entry of material into the airway. Simultaneously, the upper esophageal sphincter relaxes to allow passage of the bolus. Disruption of any of these protective mechanisms increases the likelihood of laryngeal penetration or aspiration¹⁹⁻²⁰.

Oropharyngeal dysphagia is most commonly associated with neurological and neuromuscular disorders. Stroke remains one of the leading causes, particularly when lesions affect the brainstem or cortical swallowing centers. Brainstem strokes may directly disrupt the central pattern generator responsible for coordinating swallowing reflexes. Cortical strokes can impair voluntary initiation and coordination of the oral phase. The severity of dysphagia often correlates with lesion location and extent.

Neurodegenerative disorders represent another major etiological group. In Parkinson's disease, rigidity and bradykinesia reduce the speed and strength of oropharyngeal muscle contractions. Delayed swallow initiation, reduced tongue propulsion, and decreased laryngeal elevation are common findings. Dysphagia in Parkinson's disease may develop gradually and may not be recognized until complications such as aspiration pneumonia occur. Alzheimer's disease and other forms of dementia contribute to swallowing impairment through cognitive decline, reduced attention to eating, and impaired motor coordination. In advanced stages, patients may lose the ability to coordinate chewing and swallowing safely.

Amyotrophic lateral sclerosis (ALS) affects both upper and lower motor neurons, leading to progressive weakness of bulbar muscles. As bulbar involvement advances, patients develop significant difficulty managing saliva, forming a bolus, and protecting the airway. Multiple sclerosis, characterized by demyelination of central nervous system pathways, can disrupt the timing and coordination of swallowing. Traumatic brain injury and brain tumors may similarly impair neural circuits essential for safe swallowing²¹⁻²².

Peripheral nervous system disorders also contribute to neurogenic dysphagia. Guillain-Barré syndrome may cause acute weakness of cranial nerve-innervated muscles. Myasthenia gravis,

a neuromuscular junction disorder, results in fatigable weakness affecting bulbar muscles. Patients may initially swallow normally but develop difficulty as muscle fatigue progresses during a meal. Muscular dystrophies and inflammatory myopathies directly affect muscle integrity, reducing strength and coordination.

The clinical manifestations of oropharyngeal dysphagia extend beyond difficulty swallowing. Patients frequently experience coughing or choking during meals, nasal regurgitation due to impaired soft palate closure, drooling, or sensation of food remaining in the throat. A wet or hoarse voice after swallowing suggests incomplete airway protection. Recurrent chest infections may indicate chronic aspiration. Over time, inadequate oral intake may lead to weight loss, dehydration, and nutritional deficiencies.

Age-related physiological changes also increase susceptibility to oropharyngeal dysphagia. Sarcopenia of swallowing muscles, delayed reflex initiation, and reduced sensory perception collectively decrease swallowing efficiency. Although mild age-related changes may not constitute pathological dysphagia, they reduce physiological reserve and increase vulnerability during illness or stress.

Given its strong association with aspiration, early identification of oropharyngeal dysphagia is critical. Bedside screening in high-risk populations such as stroke units and long-term care facilities is essential for preventing complications. Instrumental assessments, including videofluoroscopic swallow study and fiberoptic endoscopic evaluation of swallowing, provide detailed insight into swallowing biomechanics and airway protection mechanisms²³⁻²⁴.

2.2 Esophageal Dysphagia

Esophageal dysphagia arises from impairment in the esophageal phase of swallowing. In this type, the bolus successfully passes through the oropharynx but encounters difficulty during transit through the esophagus or at the lower esophageal sphincter. Patients typically describe a sensation of food sticking in the chest or behind the sternum rather than difficulty initiating a swallow.

Esophageal dysphagia may result from structural abnormalities that narrow or obstruct the esophageal lumen. Esophageal strictures are a common cause and may develop secondary to chronic gastroesophageal reflux disease, inflammation, scarring, or caustic injury. Progressive narrowing typically causes gradual worsening of dysphagia, initially affecting solid foods and later liquids as obstruction becomes more severe.

Esophageal rings and webs are thin mucosal membranes that partially obstruct the lumen. These structures are often located in the upper esophagus and may be congenital or associated

with conditions such as iron-deficiency anemia in Plummer-Vinson syndrome. Although often asymptomatic, they can cause intermittent dysphagia, particularly with solid foods.

Esophageal diverticula represent pouch-like protrusions of the esophageal wall. Zenker's diverticulum, located at the pharyngoesophageal junction, can trap food and lead to regurgitation, halitosis, and aspiration. Larger diverticula may cause significant mechanical obstruction and discomfort²⁵⁻²⁶.

Malignancy is an important structural cause of esophageal dysphagia. Esophageal carcinoma typically presents with progressive dysphagia, weight loss, and chest discomfort. Early recognition is critical, as dysphagia may be the first symptom of underlying cancer.

In addition to structural causes, esophageal dysphagia frequently results from motility disorders. Achalasia is characterized by impaired relaxation of the lower esophageal sphincter and absence of normal peristalsis due to degeneration of inhibitory neurons in the myenteric plexus. Patients often report difficulty swallowing both solids and liquids, regurgitation of undigested food, and chest pain. Diffuse esophageal spasm involves uncoordinated, simultaneous contractions of the esophageal smooth muscle, producing intermittent dysphagia and chest discomfort.

Systemic diseases may also impair esophageal motility. Systemic sclerosis, for example, causes smooth muscle atrophy and fibrosis, leading to reduced peristalsis and increased reflux. Diabetes mellitus may cause autonomic neuropathy affecting esophageal function. Chronic inflammation and fibrosis following radiation therapy may further compromise esophageal compliance and motility.

Clinically, esophageal dysphagia tends to present without immediate coughing or choking. Instead, patients describe delayed symptoms occurring several seconds after swallowing. Regurgitation, heartburn, and chest pain may accompany the swallowing difficulty. Progressive weight loss may suggest malignancy or severe motility disorder.

Accurate differentiation between oropharyngeal and esophageal dysphagia is fundamental for directing diagnostic evaluation. Oropharyngeal dysfunction typically requires neurological assessment and swallow studies, whereas esophageal dysphagia often necessitates endoscopy, barium esophagram, or high-resolution manometry. Recognition of symptom patterns, risk factors, and associated systemic conditions enables targeted and timely intervention. In summary, dysphagia is broadly categorized into oropharyngeal and esophageal types based on the anatomical site of dysfunction. Oropharyngeal dysphagia primarily involves impaired bolus transfer and airway protection and is strongly associated with neurological and neuromuscular disorders. Esophageal dysphagia arises from structural obstruction or motility impairment

within the esophagus. Understanding these distinctions is essential for accurate diagnosis, prevention of complications, and development of individualized management strategies²⁷⁻³⁰.



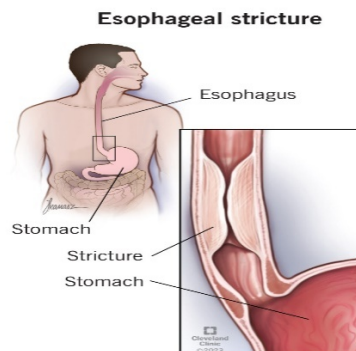

Esophageal webs are thin mucosal membranes, often associated with iron-deficiency anemia in Plummer-Vinson syndrome. Diverticula such as Zenker's diverticulum create pouch-like protrusions that trap food and cause regurgitation. Esophageal strictures may develop due to chronic acid reflux, inflammation, scarring, or tumors, leading to progressive narrowing and difficulty swallowing.



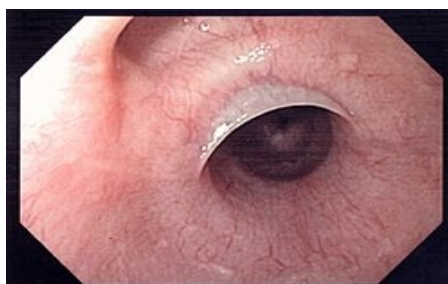

3. Etiology

3.1 Neurological Causes

Neurological disorders represent one of the most common causes of dysphagia. Stroke remains a leading cause, particularly in elderly patients. Neurodegenerative diseases such as Parkinson's disease, multiple sclerosis, and amyotrophic lateral sclerosis impair neuromuscular coordination. Peripheral neuropathies, neuromuscular junction disorders such as myasthenia gravis and Lambert-Eaton syndrome, and primary myopathies further contribute to swallowing dysfunction.

3.2 Structural Causes

Structural abnormalities account for a significant proportion of esophageal dysphagia. These include benign strictures, corrosive injuries, neoplasms, esophageal rings, webs, and

diverticula. Head and neck cancers may directly obstruct the pharynx or esophagus, compress adjacent structures, infiltrate swallowing muscles, or reduce mobility of the tongue, larynx, and pharyngeal constrictors. Post-surgical changes following procedures such as esophagectomy can alter anatomy and cause anastomotic strictures, nerve injury, muscle dysfunction, and impaired swallowing mechanics³¹⁻³².

3.3 Motility Disorders

Achalasia is characterized by impaired relaxation of the lower esophageal sphincter and absence of normal peristalsis due to degeneration of inhibitory neurons in the myenteric plexus. Diagnosis is established using high-resolution manometry, and treatment options include pneumatic dilation, botulinum toxin injection, Heller myotomy, and per-oral endoscopic myotomy. Diffuse esophageal spasm presents with uncoordinated, simultaneous contractions and progressive dysphagia. Systemic sclerosis leads to fibrosis and smooth muscle atrophy, impairing esophageal motility and increasing reflux.

3.4 Iatrogenic and Other Causes

Radiation-induced fibrosis following head and neck radiotherapy may cause long-term swallowing impairment through chronic inflammation and collagen deposition. Prolonged intubation can damage laryngeal structures and reduce airway protection. Gastroesophageal reflux disease may cause chronic inflammation and peptic strictures, contributing to esophageal dysphagia³³.



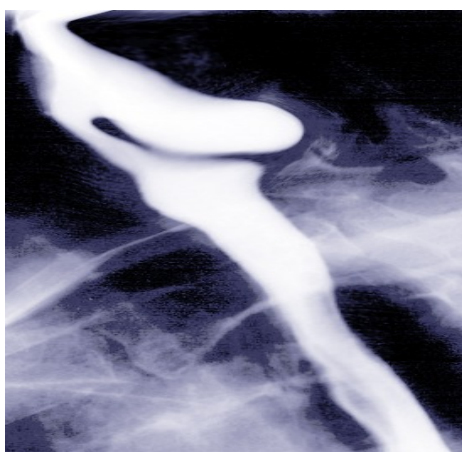

4. Diagnostic Approaches

The evaluation of dysphagia begins with screening, particularly in high-risk populations such as post-stroke patients and the elderly. Clinical assessment includes detailed history-taking, cranial nerve examination, oral motor evaluation, and bedside swallowing tests. Instrumental

assessment provides objective evaluation. Video fluoroscopic swallow study is considered the reference standard for assessing bolus flow, aspiration, and swallowing biomechanics. Fiberoptic endoscopic evaluation of swallowing allows direct visualization of pharyngeal and laryngeal structures and is useful for bedside assessment. High-resolution manometry is indicated for suspected motility disorders. Endoscopy, barium esophagram, CT, or MRI may be used when structural abnormalities are suspected.

A multidisciplinary diagnostic approach involving speech-language pathologists, otolaryngologists, gastroenterologists, radiologists, neurologists, and dietitians enhances diagnostic accuracy and treatment planning.

5. Management Strategies

The management of dysphagia is highly individualized and depends on the underlying cause, severity of impairment, patient comorbidities, nutritional status, and overall prognosis. The primary goals of treatment are to ensure safe and adequate oral intake, prevent aspiration and its complications, maintain optimal nutritional and hydration status, and improve overall quality of life. Because dysphagia may be temporary, progressive, or chronic, management plans must be dynamic and periodically reassessed.

A structured management approach generally includes compensatory strategies, rehabilitative interventions, medical and pharmacological treatment, procedural or surgical options, nutritional support, and emerging neuromodulatory therapies. These interventions may be used alone or in combination, depending on the clinical context³⁴⁻³⁵.

5.1 Compensatory Strategies

Compensatory strategies are often the first-line interventions, particularly in acute settings or when immediate safety is a concern. These strategies do not alter the underlying swallowing physiology but aim to reduce aspiration risk and improve bolus transit through adaptive techniques.

Postural modifications are commonly used to enhance airway protection. For example, the chin-tuck maneuver narrows the airway entrance and may reduce aspiration in patients with delayed swallow initiation. Head rotation toward the weaker side can redirect the bolus through the stronger pharyngeal channel. Upright positioning during and after meals reduces the likelihood of reflux and aspiration. These simple adjustments can significantly improve swallowing safety in selected patients.

Texture modification is another cornerstone of compensatory management. Altering the consistency of food and liquids can facilitate safer swallowing. Thickened liquids move more

slowly, allowing additional time for airway closure in patients with delayed reflexes. Soft or pureed diets may benefit individuals with reduced chewing ability or structural obstruction. Standardized frameworks such as the International Dysphagia Diet Standardisation Initiative (IDDSI) provide guidance for appropriate texture levels. However, long-term use of thickened liquids may reduce patient satisfaction and hydration, and therefore careful monitoring is required³⁶⁻³⁷.

Adaptive feeding techniques further support safe intake. These include smaller bolus sizes, slow pacing, alternating solids and liquids, and avoiding mixed consistencies when coordination is impaired. Specialized utensils, such as controlled-flow cups or modified spoons, may enhance independence and reduce fatigue. Caregiver education is essential to ensure consistent application of these strategies.

5.2 Rehabilitative Therapy

Unlike compensatory methods, rehabilitative therapy aims to improve the physiological function of swallowing muscles and coordination. These interventions are typically led by speech-language pathologists and are tailored to the specific deficits identified during assessment.

Swallowing exercises are designed to strengthen muscles involved in bolus propulsion and airway protection. The Shaker exercise, for instance, strengthens suprahyoid muscles to improve upper esophageal sphincter opening. Effortful swallow techniques increase tongue base retraction and pharyngeal contraction. The Mendelsohn maneuver prolongs laryngeal elevation and enhances coordination. Tongue resistance exercises may improve oral propulsion strength. Evidence suggests that consistent, targeted exercise programs can lead to measurable improvements in swallowing physiology, particularly in post-stroke patients.

Task-specific training, including repeated swallowing practice with appropriate consistencies, promotes neuroplasticity and functional recovery. In neurological disorders, early intervention may enhance compensatory neural reorganization. For progressive diseases, therapy focuses on maintaining function for as long as possible and adapting to evolving deficits.

Neuromuscular electrical stimulation (NMES) has gained attention as an adjunct therapy. This technique applies electrical impulses to stimulate swallowing muscles and enhance contraction. Although some studies demonstrate benefit in selected patient populations, evidence remains variable, and careful patient selection is necessary. NMES is generally used alongside conventional therapy rather than as a standalone treatment.

Respiratory muscle training may also improve cough strength and airway clearance, particularly in patients at risk of aspiration. Strengthening expiratory muscles enhances the effectiveness of protective cough reflexes and reduces pulmonary complications³⁸⁻³⁹.

5.3 Medical and Pharmacological Management

Medical treatment primarily targets the underlying cause of dysphagia. In patients with gastroesophageal reflux disease, proton-pump inhibitors or H₂ receptor antagonists reduce acid exposure and prevent peptic strictures. Anti-inflammatory therapy may benefit conditions such as eosinophilic esophagitis. Antibiotics are used in cases of infectious esophagitis or aspiration pneumonia.

Medication review is an important aspect of management. Sedatives, anticholinergic agents, and certain antipsychotics may impair swallowing reflexes or reduce salivary flow. Adjusting or discontinuing such medications may improve symptoms. In Parkinson's disease, optimizing dopaminergic therapy may enhance motor coordination and swallowing function.

Botulinum toxin injection into the cricopharyngeal muscle is an option for selected patients with upper esophageal sphincter dysfunction. By reducing sphincter hypertonicity, botulinum toxin may improve bolus passage. Effects are temporary and repeat injections may be necessary. This intervention is typically considered when conservative therapy fails.

In motility disorders such as achalasia, pharmacological agents including nitrates or calcium channel blockers may provide limited symptomatic relief, although definitive treatment often requires procedural intervention⁴⁰⁻⁴¹.

5.4 Procedural and Surgical Interventions

When conservative and medical treatments are insufficient, procedural or surgical interventions may be indicated. Esophageal dilation is commonly performed for benign strictures or rings. This procedure mechanically widens the narrowed segment, improving luminal patency and symptom relief.

Cricopharyngeal myotomy involves surgical division of the upper esophageal sphincter muscle to facilitate bolus passage. It is typically reserved for patients with confirmed cricopharyngeal dysfunction who do not respond to less invasive measures.

In malignant obstruction, endoscopic stenting may restore esophageal patency and improve swallowing. Palliative stenting can significantly enhance quality of life in advanced cancer cases.

Enteral feeding support becomes necessary when safe oral intake cannot be maintained. Nasogastric tubes may be used for short-term feeding, while percutaneous endoscopic gastrostomy (PEG) tubes provide long-term nutritional access. Decisions regarding feeding tube placement require careful consideration of prognosis, patient preferences, ethical principles, and quality of life. Feeding tubes do not eliminate aspiration risk entirely, particularly in cases of severe reflux or impaired airway protection ⁴².

5.5 Emerging and Novel Therapies

Advances in neuromodulation and rehabilitation technologies are expanding treatment options for dysphagia. Pharyngeal electrical stimulation has shown promise in enhancing neural plasticity and improving swallowing function in selected post-stroke patients. Repetitive transcranial magnetic stimulation and transcranial direct current stimulation are being investigated as methods to modulate cortical swallowing networks and promote recovery.

Although early results are encouraging, further large-scale clinical trials are required to establish long-term efficacy and safety. These therapies represent an evolving frontier in dysphagia management and may offer additional options for patients with refractory or severe impairment ⁴³⁻⁴⁴.

5.6 Nutritional Support and Complication Prevention

Comprehensive management includes ongoing nutritional assessment and monitoring. Dietitians play a central role in calculating caloric and protein requirements, recommending appropriate dietary modifications, and preventing malnutrition. Adequate hydration must be emphasized, especially when thickened liquids are prescribed.

Oral hygiene is another critical component of care. Poor oral health increases bacterial colonization and aspiration pneumonia risk. Regular oral cleaning, particularly in dependent patients, reduces pulmonary complications.

Monitoring for early signs of aspiration, weight loss, dehydration, and respiratory infection is essential. Timely intervention can prevent deterioration and reduce hospital admissions ⁴⁵⁻⁴⁶.

6. Importance of Multidisciplinary Care

Effective management of dysphagia requires coordinated, multidisciplinary collaboration. Because swallowing disorders involve complex interactions between neurological, structural, nutritional, and respiratory systems, no single specialty can address all aspects comprehensively.

Speech-language pathologists serve as central coordinators for swallowing evaluation and therapy. They perform clinical and instrumental assessments, design individualized rehabilitation programs, and monitor progress. Otolaryngologists evaluate structural abnormalities of the pharynx and larynx and perform surgical interventions when required. Gastroenterologists assess esophageal pathology and conduct procedures such as endoscopy, dilation, and stent placement.

Neurologists manage underlying neurological disorders contributing to dysphagia, optimizing disease-specific treatment plans. Dietitians ensure adequate caloric intake, hydration, and safe dietary modifications. Nurses provide daily monitoring, assist with feeding, and observe for signs of aspiration or nutritional decline. Physiotherapists and occupational therapists contribute to posture optimization, respiratory training, and functional independence.

This collaborative approach improves diagnostic accuracy, enhances treatment planning, and reduces complications. Multidisciplinary care also facilitates communication with patients and families, ensuring shared decision-making and alignment with patient goals. In chronic or progressive conditions, coordinated care supports long-term management and preserves quality of life⁴⁷⁻⁴⁸.

7. Conclusion

Dysphagia is a multifactorial disorder with significant clinical, nutritional, respiratory, and psychosocial implications. It is particularly prevalent among elderly individuals, stroke survivors, patients with neurodegenerative diseases, and those with structural abnormalities or malignancy. The consequences of untreated dysphagia include aspiration pneumonia, malnutrition, dehydration, prolonged hospitalization, and diminished quality of life.

Early recognition and accurate diagnosis through comprehensive clinical and instrumental assessment are essential for effective management. Treatment strategies must be individualized and may include compensatory techniques, rehabilitative therapy, pharmacological interventions, procedural treatments, and nutritional support. Emerging neuromodulatory therapies offer promising avenues for future care.

Ultimately, a multidisciplinary approach remains the cornerstone of optimal dysphagia management. Coordinated collaboration among healthcare professionals ensures safe swallowing, prevents complications, and enhances patient outcomes. Continued research into advanced diagnostic tools and innovative therapeutic strategies will further refine management and improve the lives of individuals affected by this complex condition.

Reference

1. Bhattacharyya, N. (2014). The prevalence of dysphagia among adults in the United States. *Otolaryngology–Head and Neck Surgery*, 151(5), 765–769. <https://doi.org/10.1177/0194599814549156>
2. Orimo, H., Ito, H., Suzuki, T., Araki, A., Hosoi, T., & Sawabe, M. (2006). Reviewing the definition of “elderly.” *Geriatrics & Gerontology International*, 6(3), 149–158. <https://doi.org/10.1111/j.1447-0594.2006.00341.x>
3. Sarabia-Cobo, C. M., Pérez, V., de Lorena, P., et al. (2016). The incidence and prognostic implications of dysphagia in elderly patients institutionalized: A multicenter study in Spain. *Applied Nursing Research*, 30, e6–e9. <https://doi.org/10.1016/j.apnr.2015.07.001>
4. Lin, L. C., Wu, S. C., Chen, H. S., Wang, T. G., & Chen, M. Y. (2002). Prevalence of impaired swallowing in institutionalized older people in Taiwan. *Journal of the American Geriatrics Society*, 50(6), 1118–1123. <https://doi.org/10.1046/j.1532-5415.2002.50270.x>
5. Park, Y. H., Han, H. R., Oh, B. M., Lee, J., Park, J. A., Yu, S. J., & Chang, H. (2013). Prevalence and associated factors of dysphagia in nursing home residents. *Geriatric Nursing*, 34(3), 212–217. <https://doi.org/10.1016/j.gerinurse.2013.02.014>
6. Cruz-Jentoft, A. J., Baeyens, J. P., Bauer, J. M., et al. (2010). Sarcopenia: European consensus on definition and diagnosis. Report of the European Working Group on Sarcopenia in Older People. *Age and Ageing*, 39(4), 412–423. <https://doi.org/10.1093/ageing/afq034>
7. Rothstein, R. D. (1997). A systematic approach to the patient with dysphagia. *Hospital Practice*, 32(6), 169–175. <https://doi.org/10.1080/21548331.1997.11443447>
8. Baijens, L. W., Clavé, P., Cras, P., et al. (2016). European Society for Swallowing Disorders–European Union Geriatric Medicine Society white paper: Oropharyngeal dysphagia as a geriatric syndrome. *Clinical Interventions in Aging*, 11, 1403–1428. <https://doi.org/10.2147/CIA.S107750>
9. Shaker, R. (2006). Oropharyngeal dysphagia. *Gastroenterology & Hepatology*, 2(9), 633–634.
10. Martino, R., Foley, N., Bhogal, S., Diamant, N., Speechley, M., & Teasell, R. (2005). Dysphagia after stroke: Incidence, diagnosis, and pulmonary complications. *Stroke*, 36(12), 2756–2763. <https://doi.org/10.1161/01.STR.0000190056.76543.eb>

11. Cabré, M., Serra-Prat, M., Palomera, E., Almirall, J., Pallares, R., & Clavé, P. (2010). Prevalence and prognostic implications of dysphagia in elderly patients with pneumonia. *Age and Ageing*, 39(1), 39–45. <https://doi.org/10.1093/ageing/afp100>
12. Panebianco, M., Marchese-Ragona, R., Masiero, S., & Restivo, D. A. (2020). Dysphagia in neurological diseases: A literature review. *Neurological Sciences*, 41, 3067–3073. <https://doi.org/10.1007/s10072-020-04495-2>
13. Li, Z. S., Sun, Z. X., Zou, D. W., Xu, G. M., Wu, R. P., & Liao, Z. (2006). Endoscopic management of foreign bodies in the upper-GI tract: Experience with 1088 cases in China. *Gastrointestinal Endoscopy*, 64(4), 485–492. <https://doi.org/10.1016/j.gie.2006.01.059>
14. Gennaro, N., Portale, G., Gallo, C., et al. (2011). Esophageal achalasia in the Veneto region: Epidemiology and treatment. *Journal of Gastrointestinal Surgery*, 15(3), 423–428. <https://doi.org/10.1007/s11605-010-1392-7>
15. Firth, M., & Prather, C. M. (2002). Gastrointestinal motility problems in the elderly patient. *Gastroenterology*, 122(6), 1688–1700. <https://doi.org/10.1053/gast.2002.33566>
16. Aslam, M., & Vaezi, M. F. (2013). Dysphagia in the elderly. *Gastroenterology & Hepatology*, 9(12), 784–795.
17. Rogus-Pulia, N., Wirth, R., & Sloane, P. D. (2018). Dysphagia in frail older persons: Making the most of current knowledge. *Journal of the American Medical Directors Association*, 19(9), 736–740. <https://doi.org/10.1016/j.jamda.2018.07.018>
18. Langmore, S. E. (2006). Endoscopic evaluation of oral and pharyngeal phases of swallowing. *GI Motility Online*. <https://doi.org/10.1038/gimo28>
19. Braun, T., Juenemann, M., Viard, M., et al. (2019). Adjustment of oral diet based on flexible endoscopic evaluation of swallowing (FEES) in acute stroke patients. *BMC Neurology*, 19, 282. <https://doi.org/10.1186/s12883-019-1499-8>
20. Pilz, W., Baijens, L. W., Passos, V. L., et al. (2014). Swallowing assessment in myotonic dystrophy type 1 using FEES. *Neuromuscular Disorders*, 24(12), 1054–1062. <https://doi.org/10.1016/j.nmd.2014.06.002>
21. Tye, C. B., Gardner, P. A., Dion, G. R., Simpson, C. B., & Dominguez, L. M. (2021). Impact of fiberoptic endoscopic evaluation of swallowing outcomes in neurodegenerative diseases. *The Laryngoscope*, 131(4), 726–730. <https://doi.org/10.1002/lary.28791>
22. Leder, S. B. (1999). Fiberoptic endoscopic evaluation of swallowing in patients with acute traumatic brain injury. *Journal of Head Trauma Rehabilitation*, 14(5), 448–453. <https://doi.org/10.1097/00001199-199910000-00005>
23. Simon, S. R., Florie, M., Pilz, W., Winkens, B., Winter, N., Kremer, B., & Baijens, L. W. (2020). Association between pharyngeal pooling and aspiration using FEES. *Dysphagia*, 35(1), 42–51. <https://doi.org/10.1007/s00455-019-09992-x>

24. Giraldo-Cadavid, L. F., Leal-Leaño, L. R., Leon-Basantes, G. A., et al. (2017). Accuracy of endoscopic and videofluoroscopic evaluations of swallowing. *The Laryngoscope*, 127(9), 2002–2010. <https://doi.org/10.1002/lary.26419>
25. Martin-Harris, B., Logemann, J. A., McMahon, S., Schleicher, M., & Sandidge, J. (2000). Clinical utility of the modified barium swallow. *Dysphagia*, 15(3), 136–141. <https://doi.org/10.1007/s004550010015>
26. Scheeren, B., Maciel, A. C., & Barros, S. G. (2014). Videofluoroscopic swallowing study: Esophageal alterations in patients with dysphagia. *Arquivos de Gastroenterologia*, 51(3), 221–225. <https://doi.org/10.1590/S0004-28032014000300011>
27. Rugiu, M. (2007). Role of videofluoroscopy in evaluation of neurologic dysphagia. *Acta Otorhinolaryngologica Italica*, 27(6), 306–316.
28. Kim, S. B., Lee, S. J., Lee, K. W., Lee, J. H., & Kim, D. W. (2018). Usefulness of early videofluoroscopic swallowing study in acute stroke patients with dysphagia. *Annals of Rehabilitation Medicine*, 42(1), 42–51. <https://doi.org/10.5535/arm.2018.42.1.42>
29. Hashizume, A., Banno, H., Katsuno, M., et al. (2017). Quantitative assessment of swallowing dysfunction in patients with spinal and bulbar muscular atrophy. *Internal Medicine*, 56(23), 3159–3165. <https://doi.org/10.2169/internalmedicine.8799-16>
30. Omari, T. I., Ciucci, M., Gozdzikowska, K., et al. (2020). High-resolution pharyngeal manometry and impedance: Protocols and metrics—Recommendations of a High-Resolution Pharyngeal Manometry International Working Group. *Dysphagia*, 35(2), 281–295. <https://doi.org/10.1007/s00455-019-10023-y>
31. Taira, K., Fujiwara, K., Fukuhara, T., Koyama, S., Morisaki, T., & Takeuchi, H. (2021). Evaluation of the pharynx and upper esophageal sphincter motility using high-resolution pharyngeal manometry for Parkinson's disease. *Clinical Neurology and Neurosurgery*, 201, 106447. <https://doi.org/10.1016/j.clineuro.2020.106447>
32. Jones, C. A., & Ciucci, M. R. (2016). Multimodal swallowing evaluation with high-resolution manometry reveals subtle swallowing changes in early and mid-stage Parkinson disease. *Journal of Parkinson's Disease*, 6(1), 197–208. <https://doi.org/10.3233/JPD-150687>
33. Lee, T., Park, J. H., Sohn, C., Yoon, K. J., Lee, Y. T., Park, J. H., & Jung, I. S. (2017). Failed deglutitive upper esophageal sphincter relaxation is a risk factor for aspiration in stroke patients with oropharyngeal dysphagia. *Journal of Neurogastroenterology and Motility*, 23(1), 34–40. <https://doi.org/10.5056/jnm16028>
34. Bhatia, S. J., & Shah, C. (2013). How to perform and interpret upper esophageal sphincter manometry. *Journal of Neurogastroenterology and Motility*, 19(1), 99–103. <https://doi.org/10.5056/jnm.2013.19.1.99>

35. Huang, M. H., King, K. L., Hsu, H. K., & Chien, K. Y. (1988). Esophageal manometric studies in patients with myasthenia gravis. In J. R. Siewert & A. H. Hölscher (Eds.), *Diseases of the Esophagus* (pp. 893–896). Springer.
36. Debi, U., Sharma, M., Singh, L., & Sinha, A. (2019). Barium esophagogram in various esophageal diseases: A pictorial essay. *Indian Journal of Radiology and Imaging*, 29(2), 141–154. https://doi.org/10.4103/ijri.IJRI_465_18
37. Schatzki, R. (1963). The lower esophageal ring: Long-term follow-up of symptomatic and asymptomatic rings. *American Journal of Roentgenology, Radium Therapy, and Nuclear Medicine*, 90, 805–810.
38. Khan, A. N., Said, K., Ahmad, M., Ali, K., Hidayat, R., & Latif, H. (2014). Endoscopic findings in patients presenting with oesophageal dysphagia. *Journal of Ayub Medical College Abbottabad*, 26(2), 216–220.
39. Dibble, C., Levine, M. S., Rubesin, S. E., Laufer, I., & Katzka, D. A. (2004). Detection of reflux esophagitis on double-contrast esophagrams and endoscopy using histologic findings as the gold standard. *Abdominal Imaging*, 29(4), 421–425. <https://doi.org/10.1007/s00261-003-0128-5>
40. Levine, M. S., Chu, P., Furth, E. E., Rubesin, S. E., Laufer, I., & Herlinger, H. (1997). Carcinoma of the esophagus and esophagogastric junction: Sensitivity of radiographic diagnosis. *AJR American Journal of Roentgenology*, 168(6), 1423–1426. <https://doi.org/10.2214/ajr.168.6.9168701>
41. Gupta, S., Levine, M. S., Rubesin, S. E., Katzka, D. A., & Laufer, I. (2003). Usefulness of barium studies for differentiating benign and malignant strictures of the esophagus. *AJR American Journal of Roentgenology*, 180(3), 737–744. <https://doi.org/10.2214/ajr.180.3.1800737>
42. Xiang, H., Han, J., Ridley, W. E., & Ridley, L. J. (2018). Bird's beak sign: Achalasia. *Journal of Medical Imaging and Radiation Oncology*, 62(1), 58. https://doi.org/10.1111/1754-9485.06_12784
43. Gupta, P., Debi, U., Sinha, S. K., & Prasad, K. K. (2015). Primary versus secondary achalasia: New signs on barium esophagogram. *Indian Journal of Radiology and Imaging*, 25(3), 288–295. <https://doi.org/10.4103/0971-3026.161465>
44. Khalaf, M., Chowdhary, S., Elias, P. S., & Castell, D. (2018). Distal esophageal spasm: A review. *The American Journal of Medicine*, 131(9), 1034–1040. <https://doi.org/10.1016/j.amjmed.2018.02.031>
45. Neyaz, Z., Gupta, M., & Ghoshal, U. C. (2013). How to perform and interpret timed barium esophagogram. *Journal of Neurogastroenterology and Motility*, 19(2), 251–256. <https://doi.org/10.5056/jnm.2013.19.2.251>
46. Vaezi, M. F., Baker, M. E., & Richter, J. E. (1999). Assessment of esophageal emptying post-pneumatic dilation: Use of the timed barium esophagogram. *The American Journal of Gastroenterology*, 94(7), 1802–1807. <https://doi.org/10.1111/j.1572-0241.1999.01209.x>

47. Hirano, I., Chan, E. S., Rank, M. A., et al. (2020). AGA Institute and the Joint Task Force on Allergy-Immunology Practice Parameters clinical guidelines for the management of eosinophilic esophagitis. *Gastroenterology*, 158(6), 1776–1786. <https://doi.org/10.1053/j.gastro.2020.02.038>
48. Krishnamurthy, C., Hilden, K., Peterson, K. A., Mattek, N., Adler, D. G., & Fang, J. C. (2012). Endoscopic findings in patients presenting with dysphagia: Analysis of a national endoscopy database. *Dysphagia*, 27(1), 101–105. <https://doi.org/10.1007/s00455-011-9346-0>
49. Varadarajulu, S., Eloubeidi, M. A., Patel, R. S., et al. (2005). The yield and predictors of esophageal pathology when upper endoscopy is used for the initial evaluation of dysphagia. *Gastrointestinal Endoscopy*, 61(7), 804–808. [https://doi.org/10.1016/S0016-5107\(05\)00297-X](https://doi.org/10.1016/S0016-5107(05)00297-X)